

# VISIT SUMMARY In Progress



**Kohu Morgan**

Feline  
Male (altered)  
5 years (02/13/2021)  
15.3 lb

Domestic Shorthair (DSH)  
Allergies: None  
Microchip: Not on Record  
Patient ID #67955985

**Feral fixers Feral fixers (#27180636)**

(630) 881-3977  
tnr.tammy@yahoo.com  
PO BOX 1416  
LOMBARD, IL 60148-8416

+ **Exam (Injury/Illness)**

👩 Dr. Sarah Francik | 🐾 Kohu Morgan | Feb 16, 2026

**VITALS**

|            | TODAY |     | NORMAL RANGE |
|------------|-------|-----|--------------|
| WEIGHT     | 15.3  | lb  | -            |
| TEMP       | -     | F   | 99 - 102.5   |
| HEART RATE | -     | bpm | 140 - 220    |
| RESP       | -     | bpm | 20 - 40      |
| ATTITUDE   | -     |     | -            |
| CRT        | -     | sec | 0 - 2        |
| MM         | -     |     | pk - pk      |

|              | TODAY |           | NORMAL RANGE |
|--------------|-------|-----------|--------------|
| BCS          | 8     | Obese 1-9 | 4 - 5        |
| DENTAL GRADE | -     | 0-4       | 0 - 0        |
| BP - MAP     | -     | mmHG      | -            |
| SAP          | -     | mmHG      | -            |
| BP - DAP     | -     | mmHG      | -            |
| ETCO2        | -     | mmHG      | -            |
|              | -     |           |              |

**HISTORY**

caretaker noted limping on one of the forelimbs  
feral and fractious, attempted sedation with 0.3 ml telazol IM through transfer, patient jumped, concern some may have gone SQ, not fully sedate after 15 minutes gave an additional 0.1 ml telazol IM -good sedation

**EXAM NOTES**

|                        |   |
|------------------------|---|
| <b>APPEARANCE</b>      | BAR   |
| <b>EARS</b>            | Clear of debris and inflammation  |
| <b>EYES</b>            | Eyes appear healthy with normal sight present   |
| <b>ORAL</b>            | Clean dentition, healthy oral cavity  |
| <b>THROAT</b>          | Palpates normal, no cough elicited  |
| <b>LYMPH NODES</b>     | No peripheral lymphadenopathy noted   |
| <b>CARDIOVASCULAR</b>  | Normal heart rate and rhythm  |
| <b>RESPIRATORY</b>     | Eupnic, no crackles/wheezes auscultated   |
| <b>ABDOMINAL</b>       | Abdomen is soft and comfortable   |
| <b>MUSCULOSKELETAL</b> | Ambulatory x 4. A full orthopedic exam was not performed.   |
| <b>NEUROLOGIC</b>      | Alert and appropriate mentation, no ataxia.   |
| <b>INTEGUMENTARY</b>   | Haircoat full/clean/dry - no ectoparasites noted.   |
| <b>UROGENITAL</b>      | External genitalia normal   |
| <b>RECTAL</b>          | DNP   |
| <b>NORMAL SYSTEMS</b>  | Appearance, Ears, Eyes, Oral, Throat, Lymph Nodes, Cardiovascular, Respiratory, Abdominal, Musculoskeletal, Neurologic, Integumentary, Urogenital, Rectal |

**Exam (Injury/Illness)** (CONT.) Feb 16, 2026

**ASSESSMENT**      Limping      02/16/2026      Obese      02/16/2026

**PLAN**      rec weight loss, concerned he is being over fed  
Tammy consents to radiographs-no external wounds noted on any forelimb  
DP and lateral x-rays of forelimbs-nsf or apparent reason for limping  
Tammy elects no treatment at this time  
ctm  
healthier weight around 11-12 lbs

| SERVICES                           |   |  |         |
|------------------------------------|---|--|---------|
| Telazol (100mg/ml)                 | 0.4 · Intramuscular · Right rear · Dr. Sarah Francik<br>Lot: 89904 · Exp: 05/31/2028 · Serial: PTN3176D |  | 0 . 400 |
| Radiograph - Single View (WebPACS) | -   |  | 1       |
| Exam - Rescue                      |   |  | 1       |
| Medical Waste Disposal             |   |  | 1       |

**LABS**      COMPLETE      Received on Feb 16, 2026 at 2:56 PM

TEST      RESULT

ELBOW RIGHT LAT



 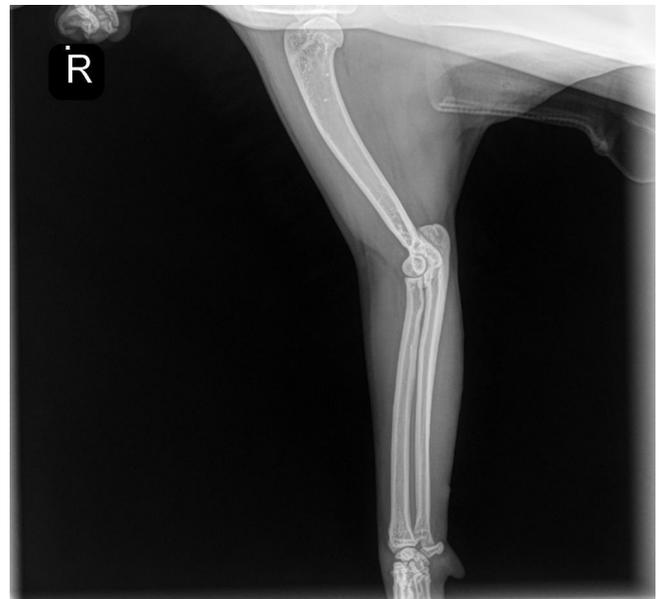  Exam (Injury/Illness) (CONT.)

Feb 16, 2026

LABS  
(CONT.)

(CONT.) **COMPLETE**

Received on Feb 16, 2026 at 2:56 PM

TEST

RESULT

ELBOW RIGHT DP



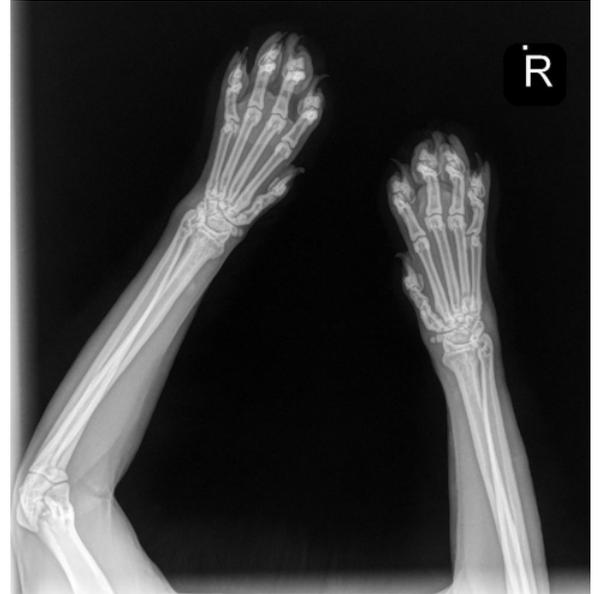

ELBOW RIGHT DP - (RETAKE)



 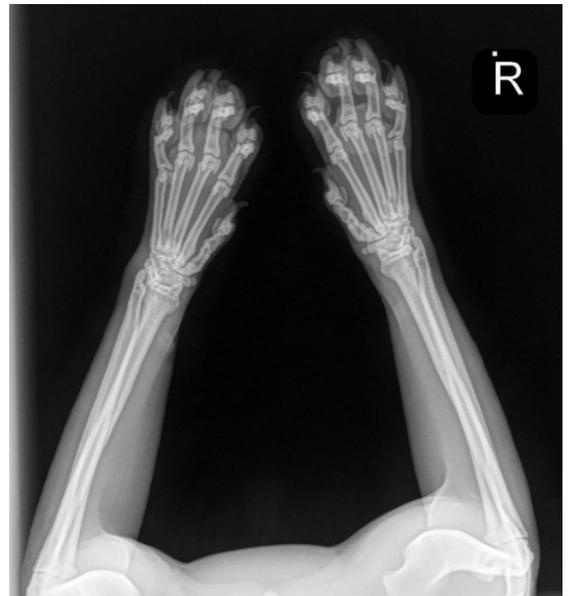  Exam (Injury/Illness) (CONT.)

Feb 16, 2026

LABS  
(CONT.)

(CONT.) **COMPLETE**

Received on Feb 16, 2026 at 2:56 PM

TEST RESULT

ELBOW LEFT LAT



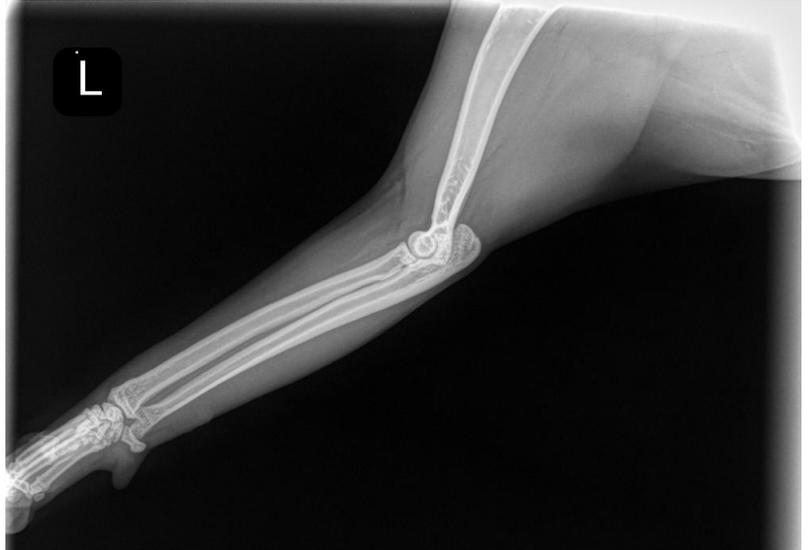

PROVIDER

090.011156

IL

LICENSE NUMBER

STATE